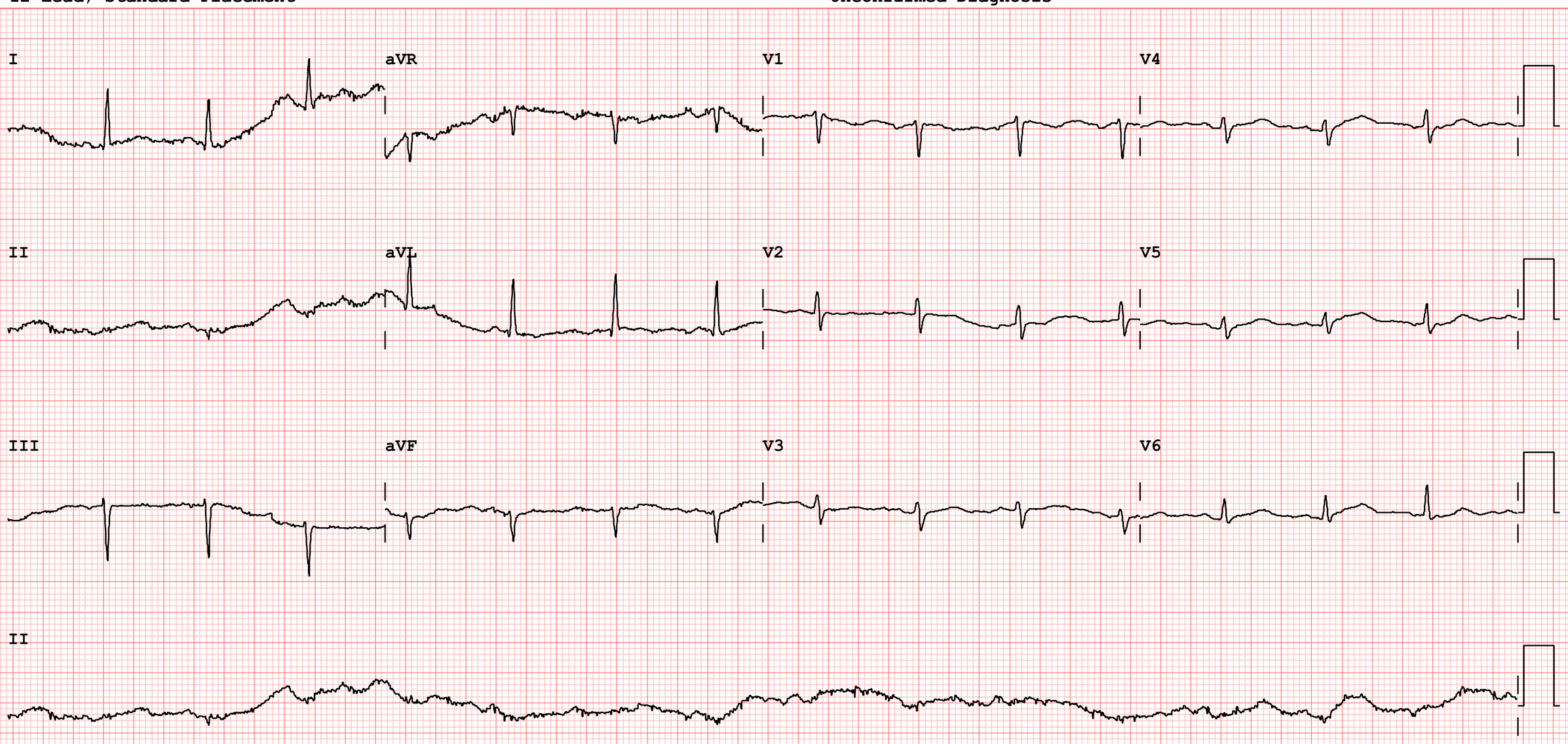
GATTEPALLY VENKATLAXMI 07/09/2020 11:35:04

70 Years Female SRINIVASA HEART CENTRE,HNK,WGL.

Rate	89	. SINUS RHYTHM	normal P axis, V-rate 50- 99
RR	674	. BORDERLINE LEFT AXIS DEVIATION	QRS axis (-15,-29)
PR	146	. LOW VOLTAGE, PRECORDIAL LEADS	precordial leads <1.0mV
QRSD	93		
QT	386		
QTcB	470		
QTcF	440		
--AXIS--			
P	28		
QRS	-26		
T	47		

- OTHERWISE NORMAL ECG -

12 Lead; Standard Placement Unconfirmed Diagnosis



Device: Speed: 25 mm/sec Limb: 10 mm/mV Chest: 10.0 mm/mV F 60~ 0.15-150 Hz 100B CL P?